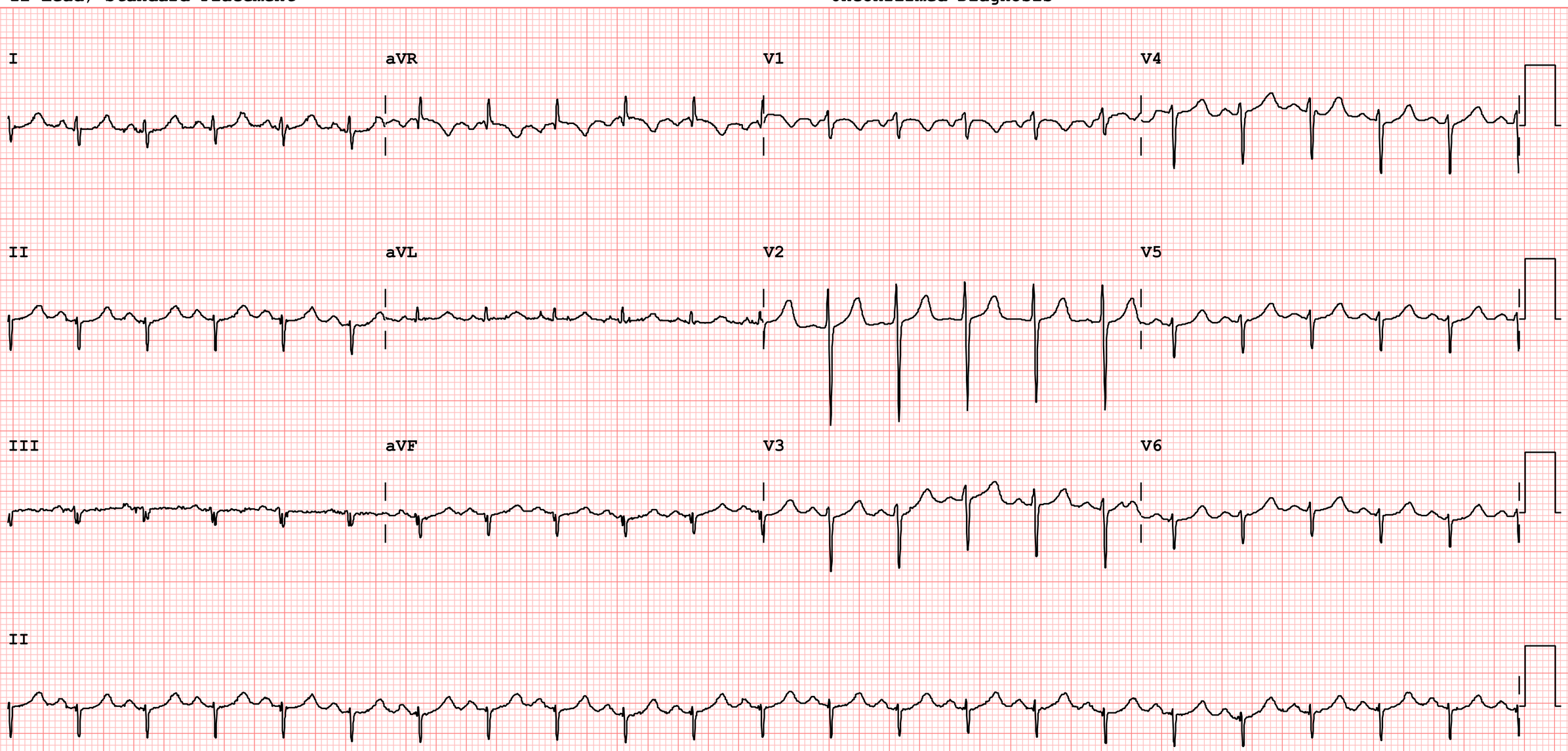
SRINIVASA 05/08/2022 11:30:02

50 Years Male SRINIVASA HEART CENTRE,HNK,WGL.

Rate	132	. SINUS TACHYCARDIA.....rate> 99
RR	455	. LEFT ATRIAL ENLARGEMENT.....P, P'>60mS, <-0.15mV V1
PR	128	. LEFT ANTERIOR FASCICULAR BLOCK.....axis(240,-40), init forces inf
QRSD	67	. BORDERLINE LOW VOLTAGE, EXTREMITY LEADS.....all extremity leads <0.6mV
QT	298	. ABNORMAL R-WAVE PROGRESSION, LATE TRANSITION.....QRS area<0 in V5/V6
QTcB	442	. BASELINE WANDER IN LEAD(S) V4
QTcF	387	
--AXIS--		
P	35	
QRS	261	
T	37	

- ABNORMAL ECG -

12 Lead; Standard Placement Unconfirmed Diagnosis



Device: Speed: 25 mm/sec Limb: 10 mm/mV Chest: 10.0 mm/mV F 60~ 0.15-150 Hz 100B CL P?